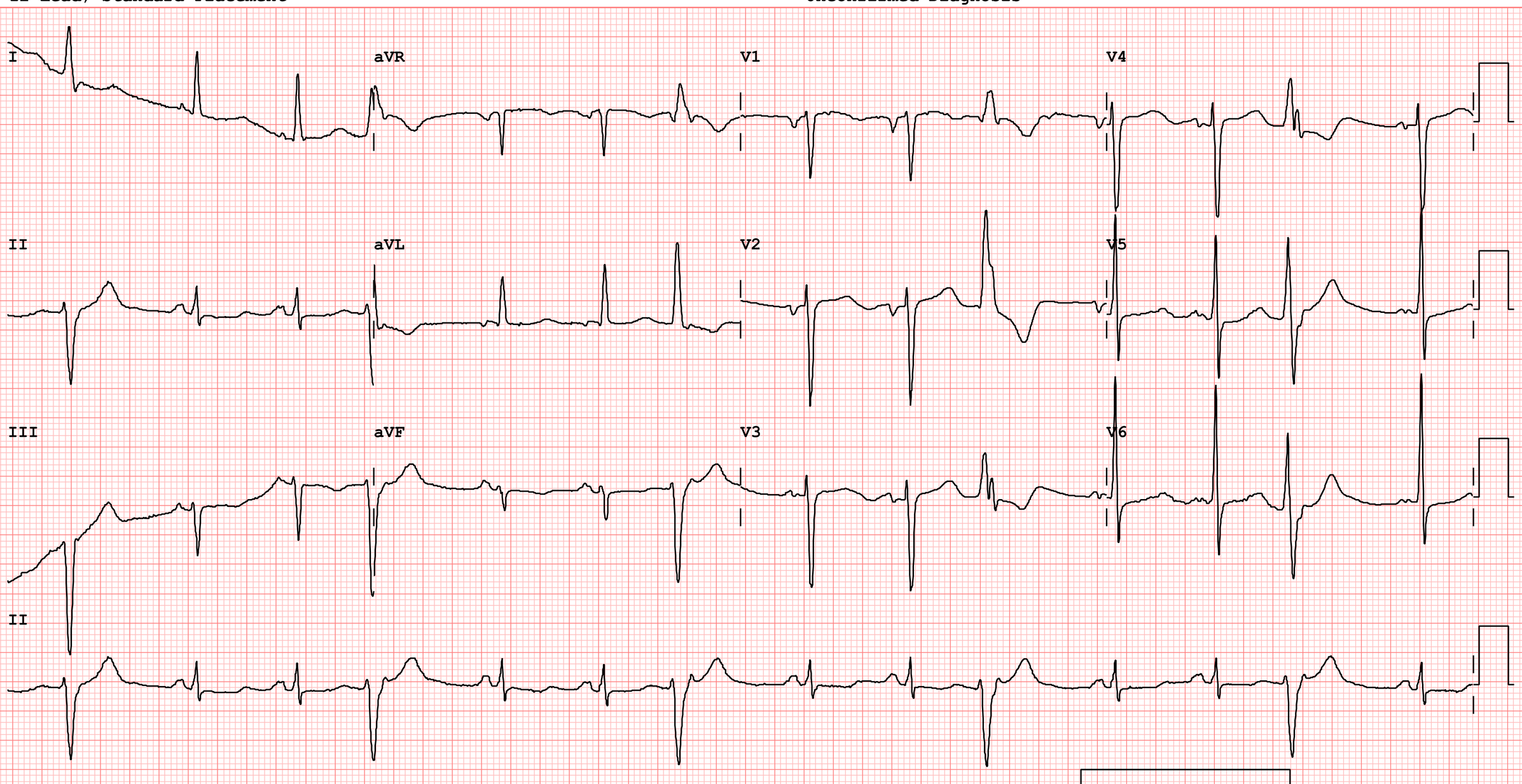
RAVULA NARSAIAH 20/09/2020 10:58:04

80 Years Male SRINIVASA HEART CENTRE,HNK,WGL.

Rate	75	. SINUS RHYTHM	normal P axis, V-rate 50- 99
RR	800	. VENTRICULAR TRIGEMINY	trigeminy string>6 w/ V complexes
PR	142	. LEFT ATRIAL ENLARGEMENT	P, P'>60mS, <-0.15mV V1
QRSD	93	. PROBABLE LEFT VENTRICULAR HYPERTROPHY	multiple LVH criteria
QT	435	. BORDERLINE T ABNORMALITIES, INFERIOR LEADS	T flat/neg, II III aVF
QTcB	486	. BORDERLINE PROLONGED QT INTERVAL	QTc >475mS
QTcF	469		
--AXIS--			
P	53		
QRS	-19		
T	-25		

- ABNORMAL ECG -

12 Lead; Standard Placement Unconfirmed Diagnosis



Device: Speed: 25 mm/sec Limb: 10 mm/mV Chest: 10.0 mm/mV F 60~ 0.15-150 Hz 100B CL P?